

Case Report

Karina Uehara, Hidehiko Iwashita, Yasuka Tanabe, Kiyoto Kurima, Mariko Oshiro, Shinichiro Kina, Atsuko Ota, Akinori Iwashita, Takao Kinjo*

Esophageal xanthoma: presence of M2 macrophages suggests association with late inflammatory and reparative processes

<https://doi.org/10.1515/med-2017-0048>

received March 31, 2017; accepted August 9, 2017

Abstract: Esophageal xanthoma is a rare lesion which is an asymptomatic small yellowish polyp, and most of the reported cases were solitary lesion. Histologically, aggregations of foam cells are found under the papillary hypertrophic squamous epithelium and the foam cells express CD68. The etiology of esophageal xanthoma is unknown. The focal irritation of the esophageal mucosa and infiltrated inflammatory cells are presumed to contribute to its pathogenesis. Although the pathogenesis may be associated with inflammation, the type and nature of the macrophages remain unclear. Here we report a 46-year-old male with esophageal xanthoma, which was incidentally

found by endoscopy. Histologically, acute inflammation was not noted, and immunohistochemistry revealed that the foam cells seen in this case of esophageal xanthoma expressed increased levels of M2 macrophage markers. These findings suggest that esophageal xanthoma is associated with late inflammatory and reparative processes long after the initial inflammation of esophageal squamous epithelium.

Keywords: Esophagus; Abnormalities; Diagnostic imaging; Pathology

1 Introduction

Esophageal xanthoma, first reported in 1984, is a very rare tumor of the esophagus [1]. Because the published literature on esophageal xanthoma is very limited, its precise incidence is unknown. Esophageal xanthoma is an asymptomatic small yellowish polyp, mostly reported as a solitary lesion [1-5]. Histologically, islands of foam cells are found under the papillary hypertrophic squamous epithelium [2-5].

The etiology of esophageal xanthoma is unknown. Skin xanthoma is frequently caused by chronic hyperlipidemia; however, only one of the reported cases on esophageal xanthoma was associated with hyperlipidemia [6], whereas the others were not correlated [1-5]. Because two reported cases on esophageal xanthoma were associated with mediastinal radiation therapy, the focal irritation and infiltrated inflammatory cells were presumed to contribute to the pathogenesis [3, 5]. Immunohistochemical studies on the foam cells in esophageal xanthoma demonstrated that they were positive for CD68 but expressed neither S-100 nor CD1a, suggesting that they were from the monocyte/macrophage lineage rather than being Langerhans cells [2-5]. Although the pathogenesis may

*Corresponding author: Takao Kinjo, Division of Morphological Pathology, Department of Basic Laboratory Sciences, School of Health Sciences, Faculty of Medicine, University of the Ryukyus, 207 Uehara, Nishihara, Okinawa 903-0215, Japan, E-mail kinjotko@med.u-ryukyu.ac.jp

Karina Uehara, Yasuka Tanabe, Kiyoto Kurima, Division of Morphological Pathology, Department of Basic Laboratory Sciences, School of Health Sciences, Faculty of Medicine, University of the Ryukyus, Okinawa, 903-0215 Japan

Hidehiko Iwashita, Department of Internal Medicine, Iwashita Medical Clinic, Okinawa, 904-2214 Japan

Kiyoto Kurima, Department of Regenerative Medicine, Graduate School of Medicine, University of the Ryukyus, Okinawa, 903-0215Japan

Mariko Oshiro, Health Information Management Major, Management and Information Science Division, Faculty of International Studies, Meio University, Okinawa, 905-8585, Japan

Shinichiro Kina, Department of Oral and Maxillofacial Functional Rehabilitation, Graduate School of Medicine, University of the Ryukyus, Okinawa, 903-0215Japan

Atsuko Ota, Akinori Iwashita, Department of Pathology, Fukuoka University Chikushi Hospital, Fukuoka, 818-0067 Japan

be associated with inflammation, the type and nature of macrophages in esophageal xanthoma remain unclear.

In inflammatory reactions, macrophages have some important functions. In acute inflammation, microbial stimuli or inflammatory cytokines (e.g., IFN- γ , TNF- α , and GM-CSF) induce M1 macrophages. M1 macrophages recruit lymphocytes and neutrophils by secreting immunostimulatory cytokines (e.g., IL-12, IL-1 β , TNF- α , IL-6, and IL-23) and augment the inflammatory response. Furthermore, M1 macrophages produce other inflammatory effector molecules such as inducible nitrogen oxidase (iNOS) for generating reactive oxygen species and nitrogen intermediates to associate directly with acute inflammation [7-10]. In the late inflammation phase, IL-4, IL-13, IL-10, and TGF- β induce M2 macrophages to suppress inflammation. M2 macrophages express CD163 and CD206, of which expression in macrophages is a characteristic of the tissues responding to late phase inflammation, and elicit reparative processes, such as scavenging cell debris, producing angiogenic factors, secreting fibrogenic cytokines, and remodeling collagenesis. M1 macrophages can differentiate into M2 macrophages by M2-inducing signals or vice versa. These phenomena represent functionally extreme phenotypes of macrophages, which show a broad range of differentiation states [7, 8].

Regarding their origins, the foam cells in oral verruciform xanthoma were reported to show characteristics of late-inflammatory macrophages. The results implied that the foam cells in oral verruciform xanthoma are related not to acute inflammation but rather to the anti-inflammatory and re-constitutive phases in late inflammation [11].

Here we report a 46-year-old male with esophageal xanthoma, which was incidentally found by endoscopy. To reveal the subtype and nature of the foam cells in the lesion, we examined the esophageal xanthoma histologically and immunohistochemically. The finding of acute inflammation was not noted in the lesion and the foam cells seen in the esophageal xanthoma expressed increased levels of M2 macrophage markers, such as CD163; however, the M1 marker (iNOS) was only slightly positive in the foam cells. These findings suggest that esophageal xanthoma is associated with late inflammatory and reparative process rather than acute inflammation.

2 Case report

A 46-year-old man visited a medical clinic to undergo an annual health examination. He had no past medical history and no clinical symptoms. The physical exami-

nation did not reveal any significant finding. Laboratory blood tests showed normal findings including LDL, HDL, and triglyceride. Routine upper gastro-intestinal endoscopy revealed no abnormality in the stomach. However, a small yellowish granular lesion approximately 10 mm in diameter was noted near the esophageal orifice (Figure 1), and a biopsy was carried out.

Histologically, the lesion comprised a mildly hyperplastic squamous epithelium with papillomatosis, but atypism was not noted. In the papilla just beneath the squamous epithelium, various sized aggregations of foam cells were found (Figure 2A). The foam cells had small round shaped nuclei located at the periphery of the cytoplasm, and had abundant granular cytoplasm (Figure 2B). In the deep submucosal layer, some lymphocytes and histiocytes were noted around small vessels. A small number of tiny foam cells were also found; however, acute inflammatory findings, such as neutrophilic infiltrate and edema were not noted (Figure 2C). Neither glycogen deposition nor organisms, such as fungus, were demonstrated on Periodic Acid Schiff (PAS) and Diastase-pretreated Periodic Acid Schiff (d-PAS) stained sections (data not shown).

The immunohistochemistry revealed that the foam cells were positive for CD68, CD163, and TGF- β while only weakly positive for iNOS (Figure 3A-D) and negative for CD30 (data not shown).

Ethical approval: The research related to human use has been complied with all the relevant national regula-



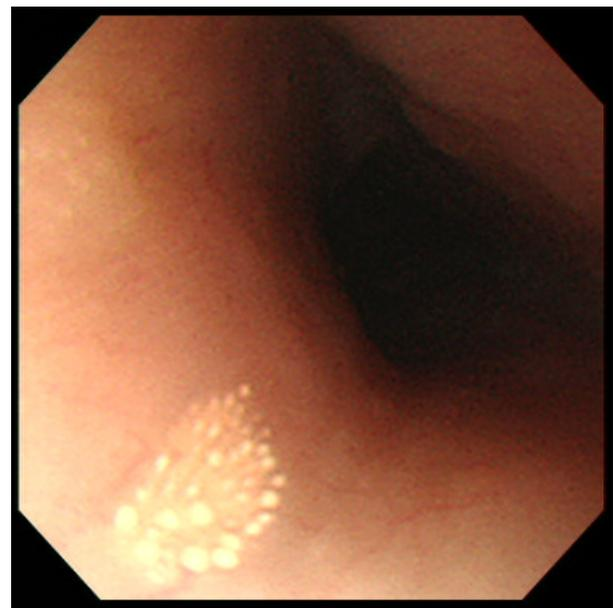

Figure 1: Endoscopic findings of esophageal xanthoma. A small yellowish granular lesion is noted in the esophageal mucosa

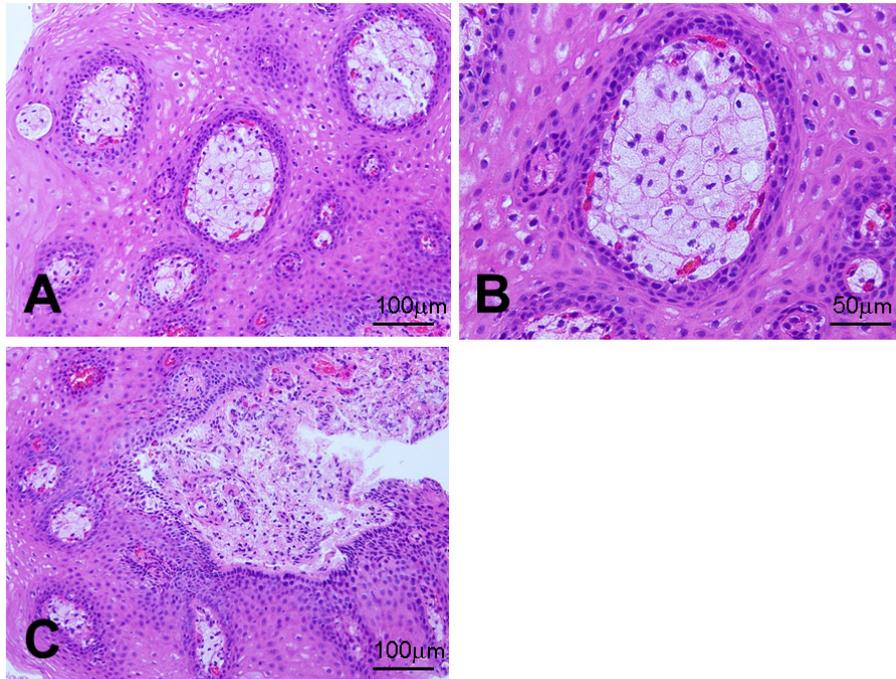

Figure 2: Histological findings of esophageal xanthoma. (A) Various sized aggregations of foam cells are found in the papillae (x200, HE). (B) The foam cells have small round-shaped nuclei located at the periphery of the cytoplasm, and have abundant granular cytoplasm (x400, HE). (C) In the deep submucosal layer, some lymphocytes and histiocytes are noted, however, acute inflammatory findings, such as neutrophilic infiltrate, edema, and small vessel formation, are not noted (x200, HE)

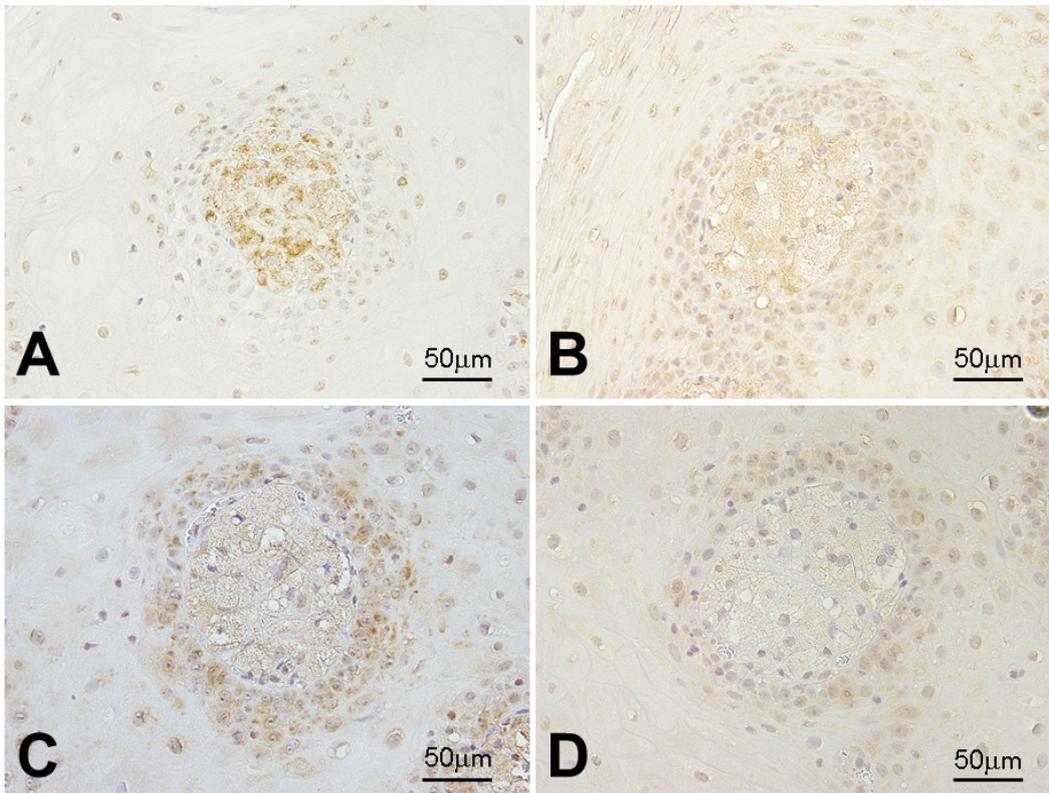

Figure 3: Expression of macrophage lineage markers in foam cells. Foam cells in xanthoma are strongly positive for CD68 (A, x400), moderately positive for CD163 (B, x400) and TGF- β (C, x400), and weakly positive for iNOS (D, x400)

tions, institutional policies and in accordance the tenets of the Helsinki Declaration.

Informed consent: Informed consent has been obtained from all individuals included in this study.

3 Discussion

Although esophageal xanthoma is thought to be rare, its precise incidence is not known, because only a limited number of cases have been reported. Esophageal xanthoma was first reported in 1984 [1], and since then, 23 cases have been published in the English literature. According to the reported cases, esophageal xanthoma is generally a solitary, small (usually 2-5 mm, maximum 10 mm), yellowish elevated lesion [2, 4, 5]. Most patients have mild or no gastrointestinal symptoms and the malignant transformation of esophageal xanthoma has never been reported.

The etiology of esophageal xanthoma remains unknown. Although one case had hyperlipidemia [6], the others had no association with abnormal lipid metabolism. These findings suggest that the pathogenesis of esophageal xanthoma is different from that of skin xanthoma, which is frequently seen in patients with chronic hyperlipidemia. Herrera-Goepfert *et al.* reported esophageal verruciform xanthoma after mediastinal irradiation and suggested that the lesion may be associated with physical stimuli causing irritation or trauma to the esophagus [3]. Becheanu *et al.* suggested that a response to focal mucosal damage may have contributed to the pathogenesis of esophageal xanthoma. They also suggested that the reason why gastric xanthoma seen more frequently than esophageal xanthoma was that trauma and inflammation are better tolerated by the esophageal squamous epithelium than by the gastric columnar epithelium [2]. However, only two cases of radiotherapy-related esophageal xanthomas have been reported, and no definitive etiology has been established in the remainder including the present case.

Rawal *et al.* reported on the macrophage subpopulations in oral verruciform xanthoma, and demonstrated that RM3/1 (reparative) and 25F9 (resident) positive macrophages were predominant over 27E10 (inflammatory) positive macrophages. They suggest that the findings of oral verruciform xanthoma are consistent either with a chronic reactive process or a pathogenetic mechanism where the role of acute inflammation-associated macrophages is limited [11].

Recently, it has been revealed that macrophages are involved in various inflammatory processes. As described earlier, the distinction between M1 and M2 macrophages reflects functional extreme phenotypes among a broad range of differentiation states. In general, M1 macrophages are associated with acute inflammatory reactions, such as phagocytosis of pathogens, antigen presentation, and cytokine secretion inducing inflammatory cell recruitment. In contrast to M1 macrophages, M2 macrophages are associated with late phase of inflammation, involving phagocytosis of cell debris and cytokine secretion, which induce fibroblast proliferation and connective tissue synthesis and deposition, thereby contributing to tissue regeneration [7, 8]. As oral verruciform xanthoma is regarded as one of the healing processes of local inflammation, Hirokawa *et al.* suggested that esophageal xanthoma is caused by chronic inflammatory processes [4].

The present case showed that the macrophages seen in the lesion of esophageal xanthoma expressed not only CD68 but also CD163; however, they expressed low levels of iNOS, and were negative for CD30, which is one of TNF- α receptor [10], demonstrating characteristics of M2 macrophages. We also found that the CD163 expressing macrophages produced TGF- β , which is related with late remodeling phase of inflammation [8]. Furthermore, neutrophilic infiltrate and edema were not found; instead, a small number of lymphocytes and histiocytes were noted in the subepithelial layer. These findings suggest that esophageal xanthoma is associated with the late inflammatory and reparative phase, rather than the acute inflammatory phase. According to the two cases of esophageal xanthoma after mediastinal radiation therapy, the lesions were found 3 years and 33 months after the therapy, respectively [3, 5]. The duration between radiation therapy and endoscopy may support the idea that esophageal xanthoma is associated with late inflammatory and reparative processes after initial injury of the esophageal squamous epithelium, however, more evidence is needed to support this claim. Endoscopists have a possibility to encounter a case of esophageal xanthoma among patients with a history of thoracic lesions. Differential diagnosis includes ectopic sebaceous glands, squamous papilloma, granular cell tumor, verrucous carcinoma and papillary squamous cell carcinoma. To make definitive diagnosis, histological examination should be performed.

4 Conclusion

In conclusion, we reported a case of esophageal xanthoma with no apparent thoracic injury or trauma. Histologically, no acute inflammatory phase was noted. Immunohistochemistry revealed that the foam cells seen in the lesion consisted of M2 macrophages. These findings suggest that esophageal xanthoma is associated with late inflammatory and reparative processes long after the initial injury of the esophageal squamous epithelium. Endoscopists have a possibility to encounter a case of esophageal xanthoma among patients with a history of thoracic lesions. Because differential diagnosis includes malignancies such as verrucous carcinoma and papillary squamous cell carcinoma, histological examination should be performed for definitive diagnosis.

Conflicts of interest: The authors declare that they have no conflicts of interest.

Acknowledgements: We thank Mr. Zensei Toyoda (University of the Ryukyus) for his technical assistance.

Authors' contributions: KU wrote the draft and reviewed the literature. HI performed endoscopic examination. YT, KK and SK analyzed immunohistochemical data and reviewed the manuscript. MO, AO and AI made the pathological diagnosis. TK conceived and designed the report. All authors approved the final version of the manuscript.

References

- [1] Remmele W, Engelsing B. Lipid island of the esophagus. Case report. *Endoscopy*. 1984;16:240-241
- [2] Becheanu G, Dumbrava M, Arbanas T, Diculescu M, Hoyeau-Idrissi N, Flejou JF. Esophageal xanthoma--report of two new cases and review of the literature. *J Gastrointest Liver Dis*. 2011;20:431-433
- [3] Herrera-Goepfert R, Lizano-Soberon M, Garcia-Perales M. Verruciform xanthoma of the esophagus. *Hum Pathol*. 2003;34:814-815
- [4] Hirokawa M, Takenaka R, Takahashi A, Sugihara K, Wada H, Tashiro T, et al. Esophageal xanthoma: report of two cases and a review of the literature. *J Gastroenterol Hepatol*. 2003;18:1105-1108
- [5] Salamanca J, Alemany I, Sosa G, Pinedo F, Hernando S, Martin-Acosta P. Esophageal verruciform xanthoma following radiotherapy. *Gastroenterol Hepatol*. 2012, 35:317-320
- [6] Stolte M, Seifert E. Lipid islands in the esophagus. *Leber Magen Darm*. 1985;15:137-139
- [7] Dey A, Allen J, Hankey-Giblin PA. Ontogeny and polarization of macrophages in inflammation: blood monocytes versus tissue macrophages. *Front Immunol*. 2014;5:683
- [8] Sica A, Erreni M, Allavena P, Porta C. Macrophage polarization in pathology. *Cell Mol Life Sci*. 2015;72:4111-4126
- [9] Jurisic V, Terzic T, Colic S, Jurisic M. The concentration of TNF- α correlate with number of inflammatory cells and degree of vascularization in radicular cysts. *Oral Dis*. 2008;14:600-605
- [10] Jurisic V, Srdic-Rajic T, Konjevic G, Bogdanovic G, Colic M. TNF- α induced apoptosis is accompanied with rapid CD30 and slower CD45 shedding from K-562 cells. *J Membrane Biol*. 2011;239:115-122
- [11] Rawal SY, Kalmar JR, Tatakis DN. Verruciform xanthoma: immunohistochemical characterization of xanthoma cell phenotypes. *J Periodontol*. 2007;78:504-509